## APPENDIX

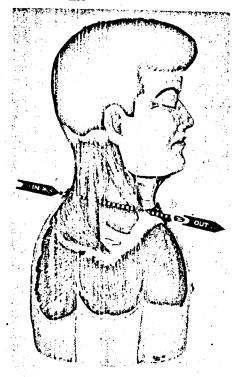

Сомміваюм Ехнівіт 385

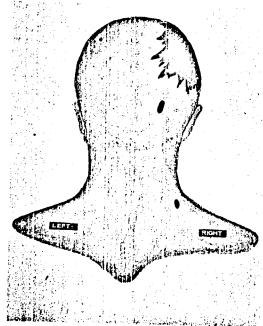

COMMISSION EXHIBIT 886

These are the "artist's representation of the President's wounds. Compare them with the autopsy chart on the opposite page, which clearly shows that the rear wound was in the back, not the neck. The FBI report also locates this wound in the back (see page 195) and gives not this flat angle but one of 45 to 60 degrees.

follows 109

AUTOPSY DESCRI	OPTIVE SHEET
NIS / ASS	27 20m
NAME:	
DATE/HOUR EXP	RED:
PHYSICAL DESCR	IPTION BAC
Hoighti	4. Woight
Cojor eyes	
MEIOHIS: (Ores	a, maldae ,a
Ling, Rt. 5	:3310
LUNO, LT.	7290
BRAIN	<u> </u>
SPLEE 90	
THOUS	
HEART MEASUREM	errs: A Z
•	LW
NOTES:	$\sim$
· OSu	to of
	K-V
>000	
	p.
- / λ	
$\mathcal{H}$	
(I)	•
$\mathcal{H}_{\mathcal{H}}$	( <del></del>
411	V
	Y

Сомъ