APPENDIX



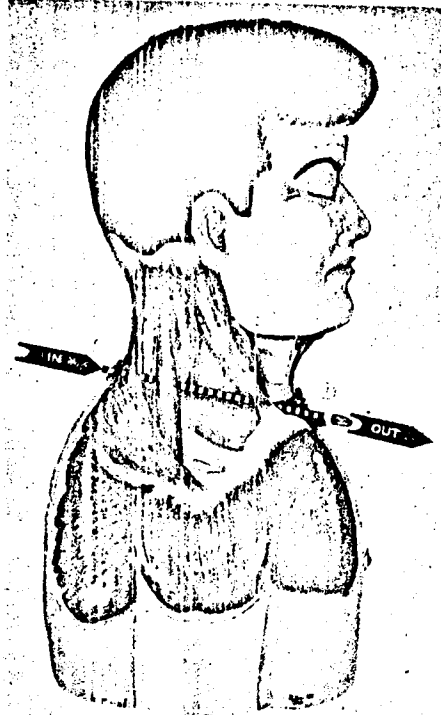

COMMISSION EXHIBIT 385



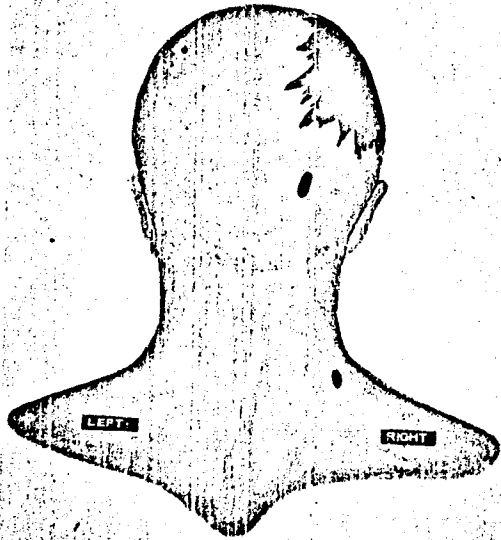

COMMISSION EXHIBIT 386

These are the "artist's representation of the President's wounds. Compare them with the autopsy chart on the opposite page, which clearly shows that the rear wound was in the back, not the neck. The FBI report also locates this wound in the back (see page 195) and gives not this flat angle but one of 45 to 60 degrees.

follows 109

AUTOPSY DESCRIPTIVE SHEET

NO. / A.S. / 2 / 20 / 11

NAME: _____

DATE/HOUR EXPIRED: _____

PHYSICAL DESCRIPTION: RAC _____

Height _____ in. Weight _____

Color eyes _____ Pupils _____

WEIGHTS: (Gross, unless g)

LUNG, RT. 2330

LUNG, LT. 2290

BRAIN _____

SPLEEN 90

THYROID _____

HEART MEASUREMENTS: A 7

LVM _____

NOTES:



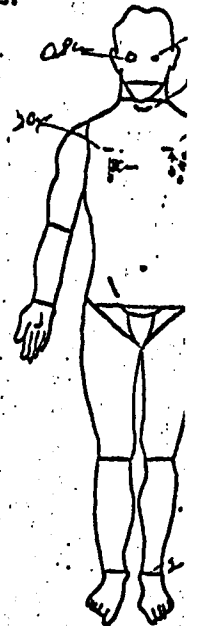

COMB